Instructions:

0

The Concept



1 Note that the opposing sides of the wedge are flat and the side toward band/tooth are biometrically concave



2 The image shows how intimately the wedges "nest" into each other.



3 The red area illustrates the groove in receiving wedge matches and guides the tip of the counter wedge in red.

1

ABC Wedge with sectional matrices



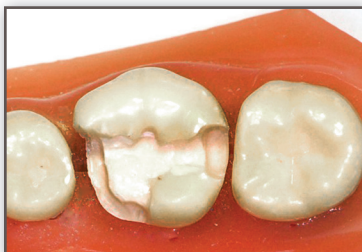

1 ML cusp missing. Distal box within normal limits.



2 Sectional matrices work well for MOL and DO requirements.



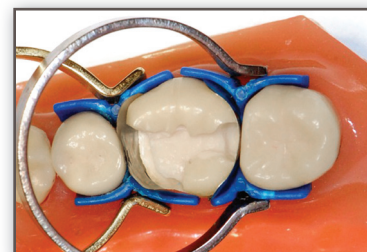

3 Both MegaRings provide separation and stability. Gold is preferred in most situations for perfect alignment.

2

ABC Wedge with Tofflemer



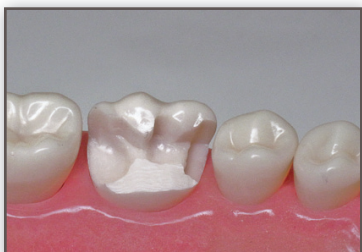

1 Entire lingual aspect is fractured/decayed off. Tofflemer is the only option.



2 A full contour Tofflemer is modified to eliminate buccal overlap.



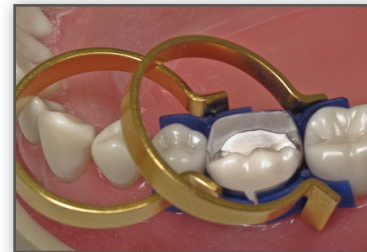

3 Two gold MegaRings create separation and stability.

3

ABC Wedge Clinical Case, DOL Composite



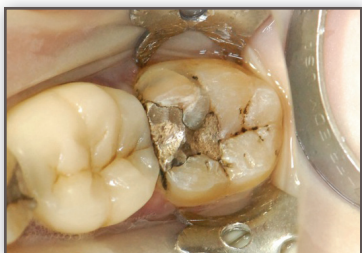

1 Failed Amalgam.



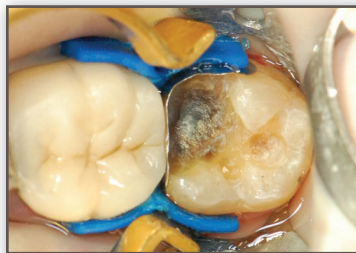

2 ABC Wedge supports the matrix.



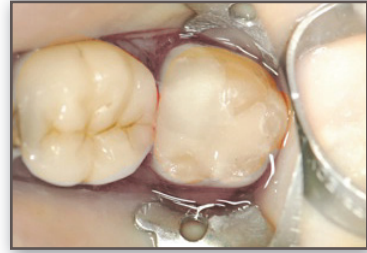

3 Final restoration.

